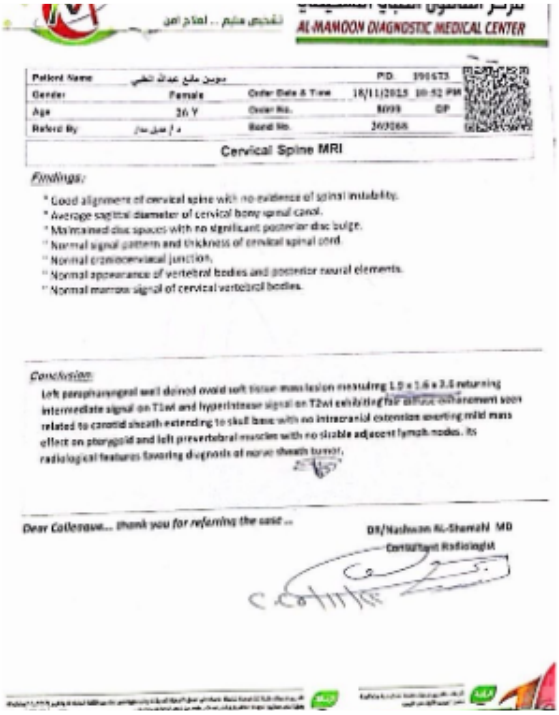


AL-MAMOON DIAGNOSTIC MEDICAL CENTER

Cervical Spine MRI

Findings:

* Good alignment of cervical spine with no evidence of spinal instability.
* Average sagittal diameter of cervical bony spinal canal.
* Maintained disc spaces with no significant posterior disc bulge.
* Normal signal pattern and thickness of cervical spinal cord.
* Normal craniocervical junction.
* Normal appearance of vertebral bodies and posterior neural elements.
* Normal marrow signal of cervical vertebral bodies.

Conclusion:

Dear Colleague... thank you for referring the case ...

help mijn tante als u kan

Noodhulp gevraagd – Tumoroperatie voor mijn tante (4.000€ nodig)

Donate on the fundraising campaign

Scan and Donate

Point your phone's camera at the QR code.

Or go to

ftp.steunactie.nl/en/-58797

Fundraiser organised by

Fares hakim