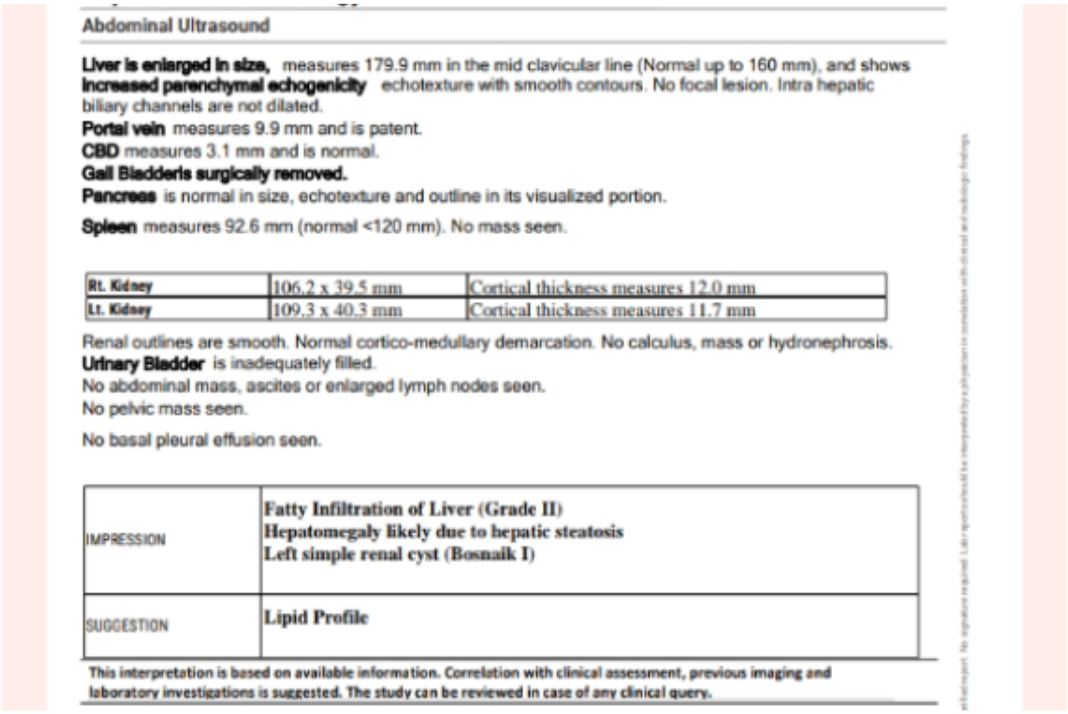


Abdominal Ultrasound

Liver is enlarged in size, measures 179.9 mm in the mid clavicular line (Normal up to 160 mm), and shows **increased parenchymal echogenicity** echotexture with smooth contours. No focal lesion. Intra hepatic biliary channels are not dilated.
Portal vein measures 9.9 mm and is patent.
CBD measures 3.1 mm and is normal.
Gall Bladderis surgically removed.
Pancreas is normal in size, echotexture and outline in its visualized portion.
Spleen measures 92.6 mm (normal <120 mm). No mass seen.

Rt. Kidney	106.2 x 39.5 mm	Cortical thickness measures 12.0 mm
Lt. Kidney	109.3 x 40.3 mm	Cortical thickness measures 11.7 mm

Renal outlines are smooth. Normal cortico-medullary demarcation. No calculus, mass or hydronephrosis.
Urinary Bladder is inadequately filled.
No abdominal mass, ascites or enlarged lymph nodes seen.
No pelvic mass seen.

No basal pleural effusion seen.

IMPRESSION	**Fatty Infiltration of Liver (Grade II)** **Hepatomegaly likely due to hepatic steatosis** **Left simple renal cyst (Bosnaik I)**
SUGGESTION	**Lipid Profile**

This interpretation is based on available information. Correlation with clinical assessment, previous imaging and laboratory investigations is suggested. The study can be reviewed in case of any clinical query.

Help My Mother Get Urgent Medical Treatment – Your Support Can Save...

My mother is battling a serious medical condition, and we urgently need funds for her treatment.

Donate on the fundraising campaign

Scan and Donate

Point your phone's camera at the QR code.

Or go to

ftp.steunactie.nl/en/-47712



Fundraiser organised by

Huma Zeeshan